

CASE REPORT Open Access

# Uncommon cause for anterior knee pain - Aggressive aneurysmal bone cyst of the patella

Maurice Balke<sup>1\*</sup>, Nicolas Dedy<sup>2</sup>, Jonas Mueller-Huebenthal<sup>3</sup>, Dennis Liem<sup>2</sup>, Jendrik Hardes<sup>2</sup>, Juergen Hoeher<sup>4</sup>

#### **Abstract**

A 56-year-old man presented with a two month history of increasing anterior knee pain without previous trauma. As usual we recommended physiotherapy with stretching exercises of the quadriceps muscle. Since symptoms did not improve after 6 weeks MRI was performed. Surprisingly a hyperintense lobulated mass of the patella with small fluid-filled cavities at the inferior pole was revealed. We performed an open biopsy to exclude any malignancy and diagnosed an aneurysmal bone cyst. Further examination with CT scans showed an aggressive behaviour with cortical breakthrough.

We performed an intralesional curettage with additional high-speed burring and bone cement packing. Sixteen months later the patient was free from any complaints and without signs of local recurrence.

Primary bone tumors of the patella are extremely rare and occurrence of aneurysmal bone cysts in this localization is very uncommon. This case report indicates that although anterior knee pain is a very frequent and usually harmless symptom, it is essential to consider that it might also be caused by more severe disorders such as bone tumors.

# **Background**

Anterior knee pain usually is an insistent but harmless symptom [1]. Rarely the pain is caused by severe conditions such as bone tumors [2-4]. The majority of bone tumors affecting the patella are benign lesions with giant cell tumor of bone and chondroblastoma being the most common [2,4,5]. The occurrence of aneurysmal bone cysts (ABCs) in the patella is anecdotal [6-11]. Most published cases describe "latent" (stage I) or "active" lesions (stage II) according to the staging system of benign skeletal tumors by Enneking [12]. Aggressive (stage III) lesions as presented here occur even more rarely [11].

The subject of this report gave informed consent that the data of this case would be submitted for publication.

# Case report

In May 2008 a 56-year-old man presented at our outpatient clinic with a two month history of increasing anterior knee pain of the left leg without previous trauma. The patient did not perform any sports on a regular basis.

<sup>&</sup>lt;sup>1</sup>Department of Trauma and Orthopedic Surgery, University of Witten-Herdecke, Cologne-Merheim Medical Center, Ostmerheimer Str. 200, 51109 Cologne, Germany



Physical examination revealed a full active and passive range of motion of the left knee, but maximal flexion was painful. There was no effusion or swelling but moderate tenderness on palpation of the inferior pole of the patella. Physiotherapy with stretching exercises of the quadriceps muscle did not improve symptoms. Magnetic resonance imaging (MRI) was performed and showed a hyperintense lobulated mass with small fluid-filled cavities at the inferior pole of the patella (Figure 1). An additional CT scan revealed an osteolytic lesion with endosteal scalloping and cortical thinning (Figure 2). In June 2008 the patient was referred to a musculoskeletal tumor centre where a biopsy according to the guidelines of the musculoskeletal tumor society [13] was performed. Histology showed bony fragments with fibrohistiocytic proliferations, loosely arranged spindle cells, and several multinuclear giant cells. The cavernomatous spaces were lined with endothelial cells and contained red blood cells (Figure 3). Although the typical fluid-fluid levels on the MRI were not visible the tumor was diagnosed as a benign primary aneurysmal bone cyst (ABC). Curettage with burring and bone grafting was recommended but the patient deferred the surgery to September 2008 for occupational reasons.

<sup>\*</sup> Correspondence: balkem@kliniken-koeln.de

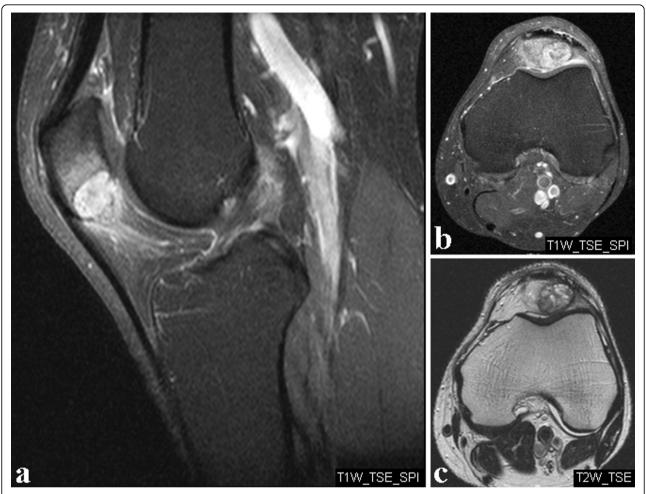

Figure 1 Magnetic resonance imaging of the left knee. MRI of the left knee showing a hyperintense lesion within the inferior pole of the patella. (a) sagittal T1, (b) axial T1, and (c) axial T2 weighted sequences.

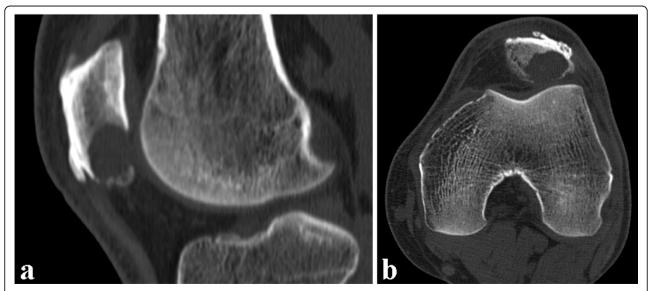

**Figure 2 Computed tomography of the left knee**. CT scan of the left patella showing an osteolytic lesion within the inferior pole of the patella. Note the cortical thinning/breakthrough as a sign for the aggressiveness of the lesion. (**a**) sagittal, (**b**) axial sequence.

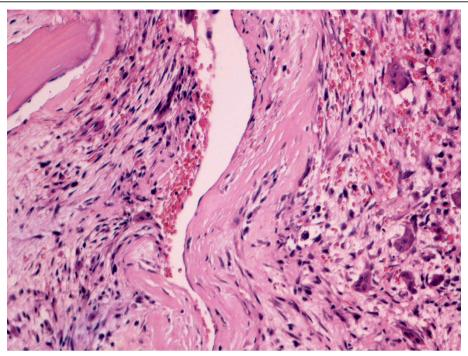

**Figure 3 Histology sample**. Histology sample showing a typical picture of aneurysmal bone cyst. Hematoxyline-Eosine stain, 20×. Cavernomatous spaces lined with endothelial cells and containing extravasated red blood cells. Note the multinucleated giant cells.

Because of the long interval we performed another CT scan of the patella that revealed a significant progression of growth from initially 2.5 ml (Figure 4a + b) to approximately 9 ml (Figure 4c + d) with cortical breakthrough. Surgery revealed a lobulated cavity filled with a mixture of blood and solid red tissue as well as a fracture of the cortex at the inferior patellar pole, with the covering cartilage still intact. We performed intralesional curettage through a lateral approach with additional high-speed burring and lavage with hydrogen peroxide. Due to the aggressiveness of the lesion we decided to fill the cavity with bone cement instead of bone graft to reduce the likelihood of recurrence. Histology confirmed the initial diagnosis of benign ABC. The further treatment consisted of full weight-bearing of the left leg and physiotherapy to regain full range of motion.

At last follow up in February 2010 the patient was free of complaints and had a full range of motion. The standard radiographs showed regular placement of the bone cement without evidence of local recurrence (Figure 5). After 17 months the inferior cortex is remodelled (Figure 5a), but there are also degenerative changes in the femoropatellar joint (Figure 5b). However this did not cause clinical symptoms. The knee society score, the Lysholm score and the WOMAC osteoarthritis index showed excellent results with 100 points each.

## Discussion

Anterior knee pain is a common clinical symptom. It can be caused by a variety of anatomical structures such as patellofemoral cartilage, anterior capsule, subchondral bone, synovial tissue, infrapatellar fat pad, and patellar tendon [1]. The pain may be related to several disorders such as patellar tendonitis [14], hypertrophic synovial plicae or so called chondromalacia patellae [15]. In most cases no specific cause is identified.

However, anterior knee pain may also be the first symptom of a bone tumor. Primary intraosseus lesions of the patella are very rare and a number of differential diagnoses need to be considered [2-4]. The majority of these lesions are benign with giant cell tumor of bone and chondroblastoma being the most common diagnoses [2,4,5].

Aneurysmal bone cysts account for 1% to 2% of all primary bone tumors, usually present in the first two decades of life, and exhibit a slight female preponderance [16]. ABCs are usually osteolytic lesions consisting of a lobulated blood-filled cavity including giant cellrich soft tissue. On standard radiographs they present as an osteolytic lesion. Magnetic resonance imaging typically shows fluid-fluid levels, ABCs usually occur within the metaphyses of the long bones; affection of the patella is seldom [6-11].

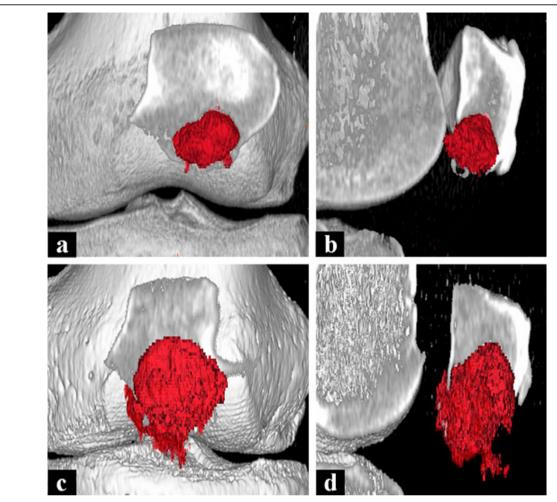

**Figure 4 CT-scans with three-dimensional reconstruction and volume analysis.** Three-dimensional reconstructions of CT-scans showing the significant progress of the lesion from May (a + b) to August 2008 (b + c).

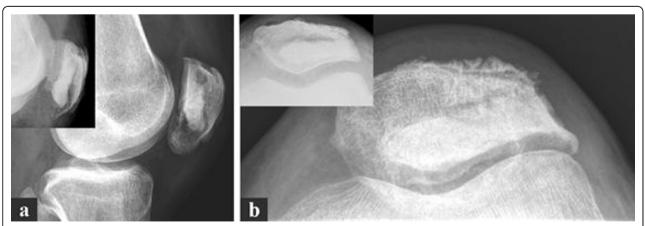

**Figure 5 Radiographs of the left patella after bone cement packing**. Radiographs of the patella 17 months after surgery. The small X-rays were performed 1 week after filling of the cavity with bone cement. Note the lack of the inferior cortex of the patella (**a - small**), which is remodelled at last follow-up. **b** shows degenerative changes at last follow-up but without clinical symptoms.

According to Enneking benign bone tumors can be graded in three stages: stage I lesions are latent with a well defined border, stage II lesions are active with expanding growth causing cortical thinning, and stage III lesions are aggressive with cortical breakthrough and invade the soft-tissue occasionally [12]. Most of the reported ABCs of the patella were stage I or II lesions [6-9,11]. Due to cortical breakthrough our case is referred to as a stage III lesion. The generally recommended treatment consists of curettage and autogenous bone grafting for stage I and II lesions, sometimes added by chemical adjuvants [16,17]. Some authors recommend wide resection/total patellectomy for stage III lesions [6].

Since the typical fluid-fluid levels were not visible in the MRI, we performed an open biopsy to exclude any malignancy. Finally, we treated our patient with curettage, additional burring with a high-speed burr and lavage of hydrogen peroxide. Due to the aggressiveness of the lesion we decided to used bone cement packing as an additional adjunct. This combination has been shown to significantly reduce the local recurrence rate in biologically comparable tumors such as giant cell tumors of bone [5]. Despite the cortical breakthrough total patellectomy or resection of the inferior patellar pole seemed to be an over treatment, especially because the main retropatellar surface was not affected. At last follow-up one year after surgery the patient was free from complaints and without any signs of recurrence.

In conclusion, although anterior knee pain is a usually harmless symptom, it is essential to consider that it might also be caused by more severe disorders such as bone tumors.

#### Consent

Written informed consent was obtained from the patient for publication of this case report.

#### Acknowledgements

Sincere thanks to Prof. Gabriele Koehler from the Gerhardt-Domagk-Institute for Pathology, University of Muenster, Germany, for providing the histological figure and to Maryam Balke, MD, for critical review and correction of the manuscript.

#### **Author details**

<sup>1</sup>Department of Trauma and Orthopedic Surgery, University of Witten-Herdecke, Cologne-Merheim Medical Center, Ostmerheimer Str. 200, 51109 Cologne, Germany. <sup>2</sup>Department of Orthopaedic Surgery, University Hospital Muenster, Albert-Schweitzer-Str. 33, 48149 Muenster, Germany. <sup>3</sup>Department of Radiology, Cologne Triangle, Ottoplatz 1, 50679 Cologne, Germany. <sup>4</sup>Division of Sports Medicine, Trauma Department, Hospital Cologne-Merheim, Ostmerheimer Str. 200, 51109 Cologne, Germany.

### Authors' contributions

All authors co-wrote the paper and discussed the results and commented on the manuscript. All authors read and approved the final manuscript.

#### Competing interests

The authors declare that they have no competing interests.

Received: 3 December 2009 Accepted: 1 April 2010 Published: 1 April 2010

#### References

- Biedert RM, Sanchis-Alfonso V: Sources of anterior knee pain. Clin Sports Med 2002. 21:335-347. vii.
- Donati D, Zavatta M, Gozzi E, Giacomini S, Campanacci L, Mercuri M: Modular prosthetic replacement of the proximal femur after resection of a bone tumour a long-term follow-up. J Bone Joint Surg Br 2001, 83:1156-1160.
- Ferguson PC, Griffin AM, Bell RS: Primary patellar tumors. Clin Orthop Relat Res 1997. 199-204.
- Singh J, James SL, Kroon HM, Woertler K, Anderson SE, Davies AM: Tumour and tumour-like lesions of the patella–a multicentre experience. Eur Radiol 2009, 19:701-712.
- Balke M, Schremper L, Gebert C, Ahrens H, Streitbuerger A, Koehler G, Hardes J, Gosheger G: Giant cell tumor of bone: treatment and outcome of 214 cases. J Cancer Res Clin Oncol 2008, 134:969-978.
- Oh JH, Kim HH, Gong HS, Lee SL, Kim JY, Kim WS: Primary aneurysmal bone cyst of the patella: a case report. J Orthop Surg (Hong Kong) 2007, 15:234-237.
- 7. Faris WF, Rubin BD, Fielding JW: Aneurysmal bone cyst of the patella. A case report. J Bone Joint Surg Am 1978, 60:711.
- Castro MD, Irwin RB: Aneurysmal bone cyst of the patella. Am J Orthop 1996. 25:717-719.
- Pevny T, Rooney RJ: Case report 876: Aneurysmal bone cyst of the patella. Skeletal Radiol 1994, 23:664-667.
- Copeland CX Jr, Enneking WF, Robbins WJ: Aneurysmal bone cyst of the patella. A report of two cases. Clin Orthop Relat Res 1966, 45:145-150.
- Reddy NS, Sathi VR: Primary aneurysmal bone cyst of patella. Indian J Orthop 2009, 43:216-217.
- Enneking WF: A system of staging musculoskeletal neoplasms. Instr Course Lect 1988, 37:3-10.
- Mankin HJ, Gebhardt MC, Jennings LC, Springfield DS, Tomford WW: Longterm results of allograft replacement in the management of bone tumors. Clin Orthop Relat Res 1996, 86-97.
- Duri ZA, Aichroth PM, Wilkins R, Jones J: Patellar tendonitis and anterior knee pain. Am J Knee Surg 1999, 12:99-108.
- Bentley G: Anterior knee pain: diagnosis and management. J R Coll Surg Edinb 1989, 34:S2-3.
- Mendenhall WM, Zlotecki RA, Scarborough MT, Gibbs CP, Mendenhall NP: Giant cell tumor of bone. Am J Clin Oncol 2006. 29:96-99.
- Mankin HJ, Hornicek FJ, Ortiz-Cruz E, Villafuerte J, Gebhardt MC: Aneurysmal bone cyst: a review of 150 patients. J Clin Oncol 2005, 23:6756-6762.

# doi:10.1186/1758-2555-2-9

Cite this article as: Balke *et al.*: Uncommon cause for anterior knee pain - Aggressive aneurysmal bone cyst of the patella. Sports Medicine, Arthroscopy, Rehabilitation, Therapy & Technology 2010 **2**:9.

# Submit your next manuscript to BioMed Central and take full advantage of:

- Convenient online submission
- Thorough peer review
- No space constraints or color figure charges
- Immediate publication on acceptance
- Inclusion in PubMed, CAS, Scopus and Google Scholar
- Research which is freely available for redistribution

Submit your manuscript at www.biomedcentral.com/submit

